ABC as Easy as C1/2 not 3

Mr M J H McCarthy and
Mr S James
Spinal Consultants
Cardiff



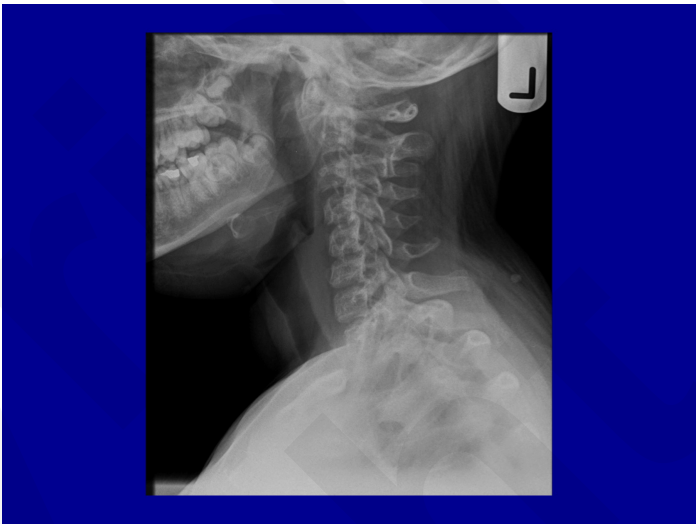

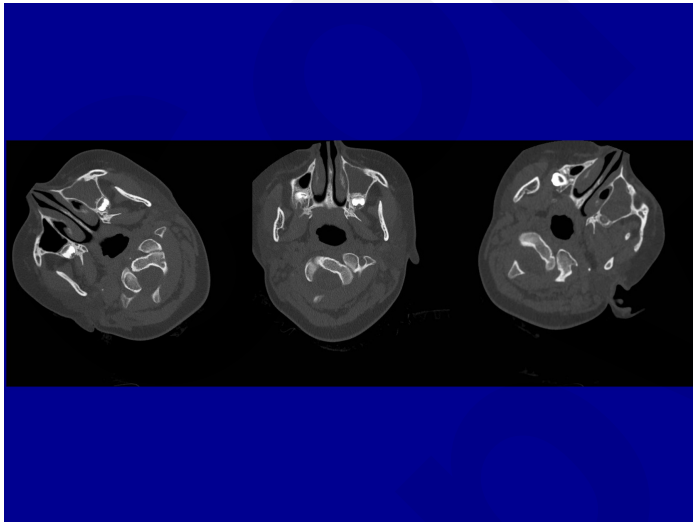

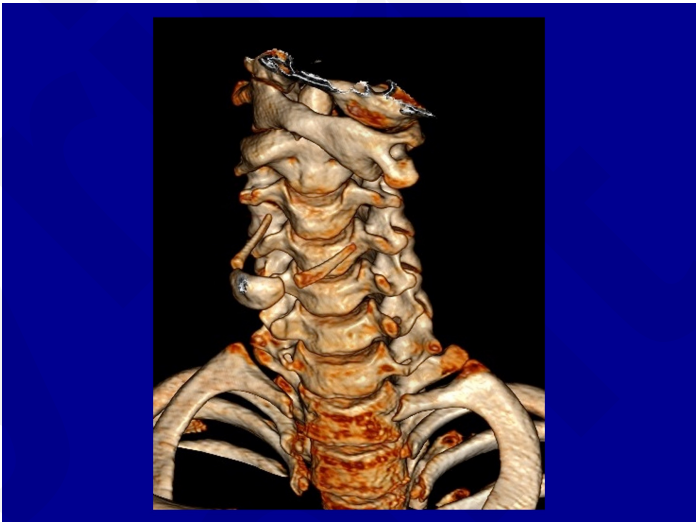

Spine

SRS FOCUS ISSUE

Management of Chronic Atlantoaxial Rotatory Fixation

Ken Ishii, MD, Yoshiaki Toyama, MD, Masaya Nakamura, MD, Kazuhiro Chiba, MD, and Morio Matsumoto, MD









Facet deformity

— + ++

Lateral inclination

< 20° 20° ≤



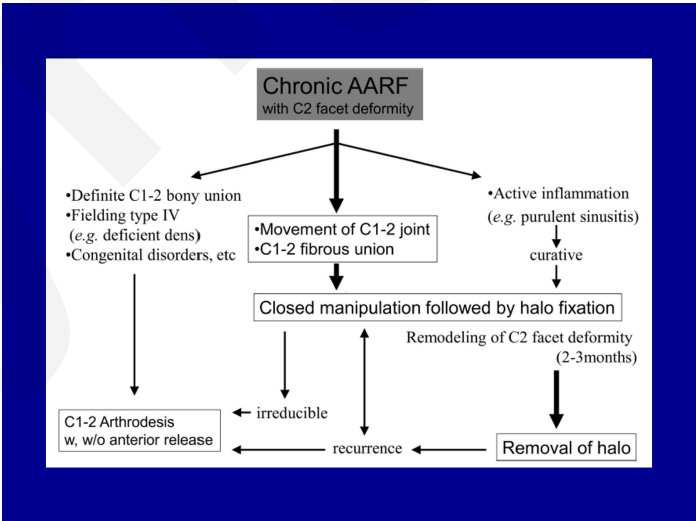

- GA
- Direct palpation
- Halo
- Traction - II
- Posterior translation - II
- Direct palpation
- Rotation - II



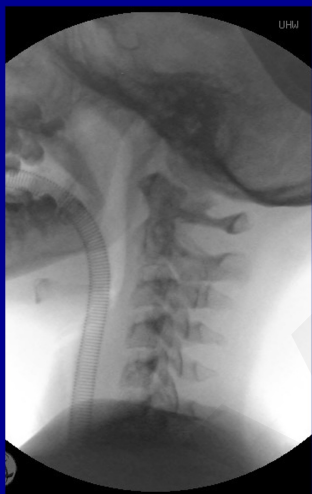

- Chronic / FAARI
- Traction 1/52
 - Stretch ligaments
- Halo-vest
- CT
 - Check reduced in halo-vest
- 8/52
 - Hold / remodelling (?)
- Then collar 4/52



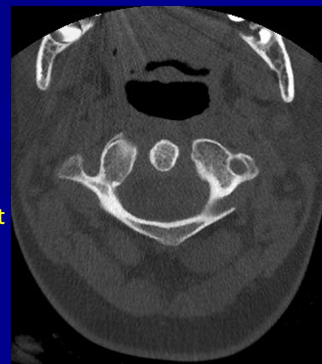

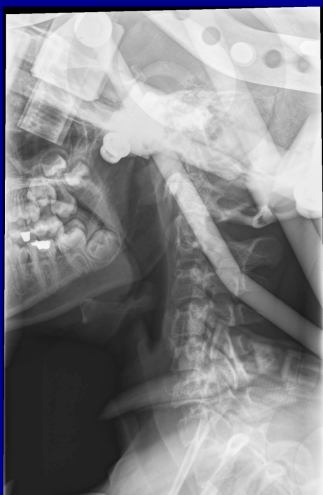

To be continued...

